A Rare Case of Dextrocardia with Situs Inversus Totalis in a Patient of Diabetic Mother

Seyed Hassan Voshtani¹, Seyedeh Niloufar Seyed Saadat², Seyed Mohammad Seyed Saadat^{2*}, Mojtaba Mehrdad³, Hassan Moladoust⁴, Ebrahim Nasiri⁴

- 1. Heshmat Heart Hospital, Department of Pediatric Cardiology, Guilan University of Medical Sciences, Rasht, Iran.
- 2. Medical Student, Student Research Committee, Guilan University of Medical Sciences, Rasht, Iran.
- 3. Razi Hospital, Department of Endocrinology, Rasht, Iran.
- 4. Cardiovascular Research Center; Guilan University of Medical Sciences, Rasht, Iran.



Dr Seyed Hassan Voshtani is a pediatric cardiologist and echocardiographist graduated from university of paris. He is a chief of the department of pediatric cardiology at the Heshmat heart hospital, Guilan University of medical sciences.

Article info: Received: 10 Jan 2013 Accepted: 5 Mar 2013

Key Words:

Congenital Heart Disease, Dextrocardia, Diabetic Mother, Infant.

ABSTRACT

Infants of diabetic mothers are significantly at higher risk for major congenital malformations, with cardiovascular anomalies that is the most frequent. In this study, we presented a rare case of dextrocardia and situs inversus totalis (mirror-image dextrocardia) with multiple congenital heart anomalies who was born from a diabetic mother.

1. Introduction



Although the causes of most birth defects are poorly understood, maternal diabetes is considered as an important risk factor for congenital heart disease (1). Infants of diabetic mothers are sig-

nificantly at higher risk for major congenital malformations, cardiovascular anomalies as the most frequent anomaly (2). Transposition of the great arteries (TGA) , ventricular septal defects (VSD), double outlet right ventricle, tricuspid atresia, truncus arteriosus and patent ductus arteriosus are the most common types of cardiac malformations that have been seen in infants of diabetic mothers (3, 4). However, to our knowledge, multiple congenital heart anomalies in conjunction with dextrocardia and situs inversus totalis in infants of diabetic mother have rarely been described in the literature.

Here, we presented a rare case of dextrocardia with situs inversus totalis (mirror-image dextrocardia) with multiple congenital heart anomalies who was born from a diabetic mother and underwent cardiac catheterization in our center.

* Corresponding Author:

Seyed Mohammad Seyed Saadat, M.D

Address: Student Research Committee, Research vice-chancellorship Building, Guilan University of Medical Sciences, Imam Khomeini Blvd, Rasht, Guilan, Iran. Tel: +98 (911) 3353229

Email: arman.saadat@gmail.com

Case Presentation

An 8-years-old girl was presented to the Heshmat hospital, a referral center for congenital heart diseases in north of Iran, with dyspnea, cyanosis, and clubbing. She was a known case of dextrocardia with transposition of the great arteries (TGA) and underwent a palliative shunt 7 years ago. Her mother was diagnosed to have diabetes in the sixth week of pregnancy. She did not started insulin therapy at that time, probably due to low socioeconomic status and poor treatment compliance or other causes. Finally, she was forced by her physician at fourth month of pregnancy to initiate the treatment by insulin. She continued the treatment until the end of pregnancy when her blood glucose returned to the normal limits but did not use it during breast feeding. However, 1.5 years later, she developed diabetes and started using metformin 500 mg three times a day. Later, she started insulin therapy because of her poor glycemic control. The mother was not smoker but his father was a smoker with a 25 pack/year history. Upon admission, the patient had respiratory distress with respiration rate of 35 per minutes. She had central cyanosis and her O2 saturation was 74 percent by pulse oximetery. Palpation at precordium revealed a ventricular tap at lower right sternal border and apex beat at 5th intercostal space in right midclavicular. There was a systolic thrill in right sternal border (RSB). In auscultation, S1 was normal and S2 was single. A 4/6 holosystolic murmur was heard in RSB.

Chest radiography demonstrated dextrocardia, with base-apex axis located in the right side, cardiomegaly (cardiothoracic ratio: 0.75), a right aortic arch, and clear lung fields with decreased pulmonary vascular markings. A gastric air bubble was in the right side, and liver shadow was seen in the left side.

The electrocardiogram showed sinus tachycardia, normal QRS axis, inverted P wave axis because of the atrials inversion. There was evidence of associated right and left ventricular hypertrophy because of transposition physiology and pulmonary stenosis. Abdominal ultrasound demonstrated the stomach and spleen on the right side and the liver on the left. The inferior vena cava was in left side.

Echocardiography demonstrated dextrocardia, complete atrial and ventricular situs inversus, severe pulmonary stenosis (PG=92mmHg), complete transposi-

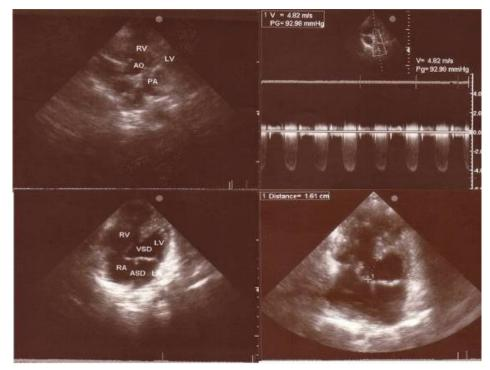

ANAT@MICAL SCIENCES

Figure 1. Echocardiogms from presented case with dextrocardia and situs inversus totalis. A) Parasternal long axis view; B) Continues wave Doppler of pulmonary artery; C & D) Apical four-chamber view shows ventricular and atrial septal defects. Apical view was taken with cursor probe direction at 9 o'clock position.

RA: right atrium; LA: left atrium; RV: right ventricle; LV: left ventricle; VSD: ventricular septal defect; ASD: atrial septal defect; PA: Pulmonary artery.

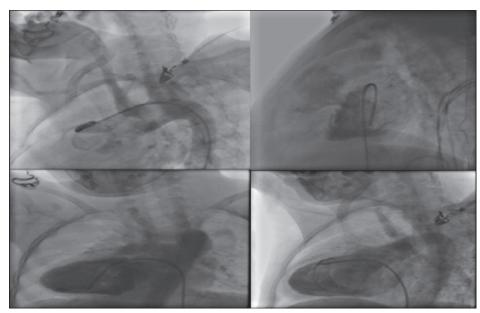

ANATOMICAL SCIENCES

Figure 2. Angiograms from presented case with dextrocardia and situs inversus totalis. A) Aortic injection shows normal coronary arteries; B) Right ventricular injection shows ventricular septal defect; C & D) Left ventricular injection shows pulmonary artery stenosis.

tion of the great arteries atrioventricular concordance, and ventriculo-arterial discordance. There was bidirectional shunting through a large-size (16 mm) nonrestrictive perimembranous ventricular septal defect, and there was bilateral shunting through large atrial septal defect (ASD). Continuous left-to-right shunting due to a large patent ductus arteriosus was also present. In addition, a 15 mm ASD was present and the aortic arch was on the right side (Figure 1).

Cardiac catheterization was performed and vein catheter was placed through femoral venous and entered inferior vena cava (IVC) and right ventricle in left side position. Systemic sample was desaturated. Right ventricle pressure was systemic. Left ventricle anterior negotiated from right ventricle via VSD. Right ventricle posterior angiogram in anteroposterior (AP) and lateral views showed large VSD, Right Aortic Arch and Dextrocardia. Left ventricle anterior angiogram in AP, left anterior oblique angiogram showed large VSD, severe pulmonary stenosis, TGA and dextrocardia.

Aorta angiogram in LAO and RAO view showed normal coronary artery (NCA) with occluded brachiocephalic-right pulmonary artery (RPA) shunt (Figure 2).

Surgical Procedure

Patient who referred to a specialized centre for surgical procedure was underwent modified Fontan operation at that center.

2.Discussion

This is a rare case of dextrocardia and situs inversus totalis in combination with multiple congenital heart anomalies who was borne from a diabetic mother. She successfully was underwent cardiac catheterization and surgical operation (modified Fontan).

Situs inversus totalis is a rare congenital anomaly, with an incidence of 1/10,000 (5), in which the cardiac apex is located on the right side of the thoracic cavity and the major visceral organs are reversed from their normal positions (6). Dextrocardia with situs inversus can be associated with congenital heart disease, which is observed in 5-10% of all cases (7). Common congenital heart defects that have been reported including simple D-transposition of the great arteries which is commonly associated with ventricular septal defect, atrial septal defect, arch obstruction, and atrioventricular valve abnormalities (8).

Infants of diabetic mother are at increased risk of congenital anomalies, mainly cardiac malformation. Congenital anomalies in infants of diabetic mother is thought to be correlated with teratogenic effects of high blood sugar during the periconception and embryogenesis period (1, 2) . The association of dextrocardia and situs inversus with diabetic mother is rarely reported in the literature. In our case, poor glycemic control in the first trimester of pregnancy is probably the main reason for congenital heart defects.

Coronary angiography was first reported in dextrocardia in 1974 (9). The most important modifications in performing coronary angiography in such patients are opposite-direction catheter rotations and mirror-image angiographic angles, i.e. anticlockwise rotation needed in the ascending aorta for right coronary artery and reversing the required right anterior oblique RAO/LAO angles, keeping the cranial/caudal tilts the same (10).

In conclusion, multiple cardiac defects including dextrocardia combined with situs inversus totalis and transposition of the great arteries could be a rare complication of uncontrolled diabetes during pregnancy. All pregnant women except low risk ones should be routinely screened for high blood sugar in the preconception period. Moreover, it seems that preconception care of diabetes using standard dietary regimen, insulin therapy and self-monitoring of blood glucose, can reduce the risk of congenital anomaly in infants of diabetic mothers (11) . In addition, cardiac catheterization and angiography could be successfully performed to evaluate congenital heart defects, assess valves functions and calculate the venous pressure plus oxygen saturation using standard methods.

References

- 1. Correa A, Gilboa SM, Besser LM, Botto LD, Moore CA, Hobbs CA, et al. Diabetes mellitus and birth defects. American Journal of Obstet Gynecol 2008; 199 (3) : 237. e1-9.
- Atasay B, Günlemez A, Saadet A. Congenital anomalies among infants of diabetic mothers. Journal of Ankara Medical School 2002; 55 (1):31-4.
- 3. Cordero L, Treuer SH, Landon MB, Gabbe SG. Management of infants of diabetic mothers. Arch Pediatr Adolesc Med 1998; 152 (3): 249-54.
- 4. Wren C, Birrell G, Hawthorne G. Cardiovascular malformations in infants of diabetic mothers. Heart 2003; 89: 1217-20.
- 5. Yamashiro S, Iha K, Akasaki M, Uezu T, Ikemura R, Nishijima I. Emergency off-pump complete arterial revascularization in a patient with dextrocardia. Gen Thorac Cardiovascular Surgery 2009; 57: 625-8.
- 6. Bindra PS, Lin D, Brozena S, Marchlinski F, Dixit S. Placement of a coronary sinus lead in a patient with dextrocardia

and situs inversus. Journal of Interv Card Electrophysiology 2006; 16 (2) : 93-5.

- Oppido G, Pace Napoleone C, Martano S, Gargiulo G. Hypoplastic left heart syndrome in situs inversus totalis. European journal of cardio-thoracic surgery: official journal of the European Association for Cardio-thoracic Surgery 2004; 26 (5): 1052-4.
- McMahon CJ, Snyder CS, Rivenes SM, Sang Jr CJ, Fraser Jr CD. Neonatal arterial switch operation for transposition of the great arteries in a patient with mirror image dextrocardia and situs inversus totalis. Tex Heart Inst Journal 2000; 27 (2): 193–5.
- 9. Ilia R, Gussarsky Y, Gueron M. Coronary angiography in a patient with mirror-image heart ("situs inversus"). International Journal of Cardiology 1988; 20 (2) : 273-5.

10. Zhang D, Yang Z, Wang L, Zhang F, Zhu T, Li C, et al. Percutaneous drug-eluting stent implantation in a patient with dextrocardia and situs inversus. International Journal of Cardiology 2008; 131 (1) : 132-3.

11. American Diabetes A. Standards of medical care in diabetes-2013. Diabetes Care 2013; 36 Suppl 1: S11-66.